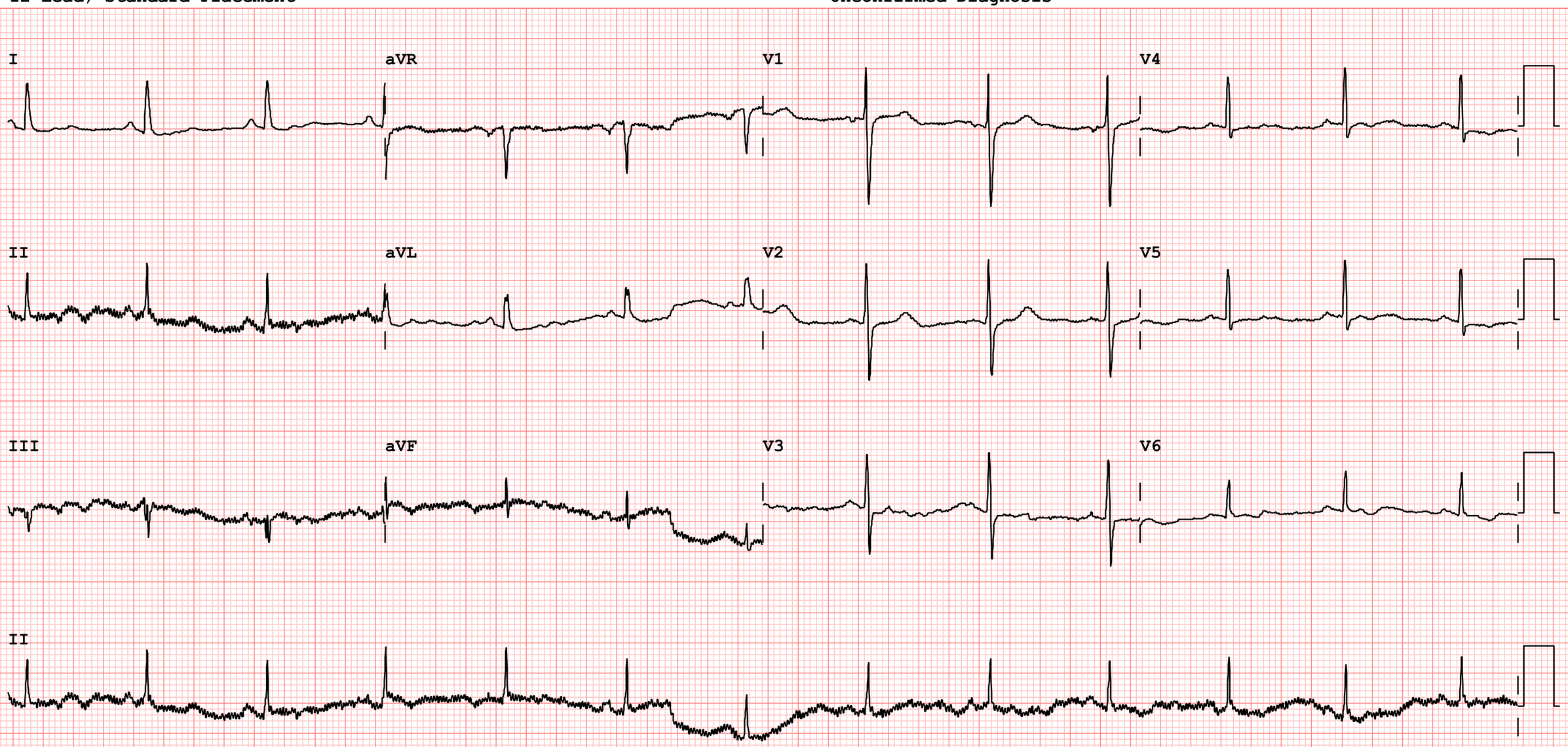
RAVULA PRAMEELA 19/12/2022 15:11:10

65 Years Female SRINIVASA HEART CENTRE,HNK,WGL.

Rate	76	. SINUS RHYTHM	normal P axis, V-rate 50- 99
RR	789	. BORDERLINE REPOLARIZATION ABNORMALITY	ST dep & abnormal T
PR	138	. ST ELEVATION, CONSIDER INFERIOR INJURY	ST >0.08mV, II III aVF
QRSD	71		
QT	407		
QTcB	458		
QTcF	440		
--AXIS--			
P	10		
QRS	11		
T	92		

- ABNORMAL ECG -

12 Lead; Standard Placement Unconfirmed Diagnosis



Device: Speed: 25 mm/sec Limb: 10 mm/mV Chest: 10.0 mm/mV F 60~ 0.15-150 Hz 100B CL P?